



NETAJI HOSPITAL

Revolutionary Healthcare

Dr. Srinivas Rao Geddam

MBBS, DNB General Surgery M.R.C.S LONDON

Asst. Prof., Dept of General & Minimal Access Surgery, VIMS Vizag

Fellow Surgical & Gynaec Oncology

Homibhaba Cancer Hospital TMC, Visakhapatnam

+91 8866 95 4466

www.drsrinivasgeddam.com

Specialist in Advanced Laparoscopic Hernia

Abdominal Wall Reconstruction (AWR), Gynaec Surgery

Breast & Colorectal Cancer Surgery, Laser Surgery

Regd. No. 81370

(5)
F

6301396703

Name: M. Saraswathi / Bhadrachalam Age: 37 Sex: F

D.M. X HTN X Allergies X

P.R: 76/min

C/O Umbilical Swelling x 10 yrs

B.P: 110/40 mm/Hg

SpO2: 98%

↓

or recent onset swelling

Temp: 37.1

no pain

over the abdomen.

BMI:

Wt: 51 kgs

- Chronic constipation x 20 days

- L.S.C.S

- hysterectomy
- 2022

O/E

M3W, hernia

Obstructed inguinal
hernia:

→ Laparoscopic Umbilical
mesh hernioplasty
↓ G.A.

S.R.

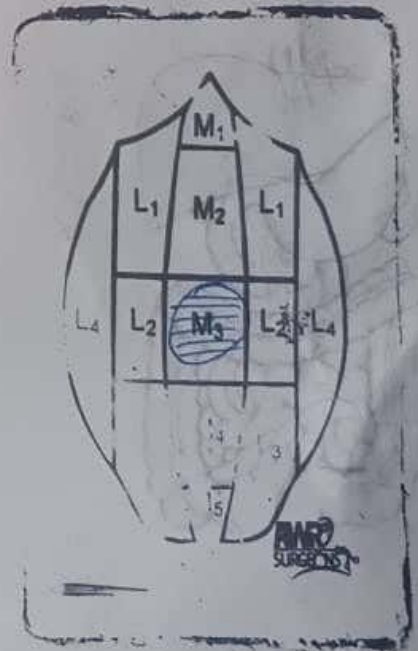

Our Services

Laparoscopic Appendix Surgery | Laparoscopic Gall Bladder Stone Surgery | Laparoscopic hernia

Laparoscopic Hysterectomy and Cyst Removal Surgery | Stapler Piles Surgery | Stapler Circumcision | Laser Piles Surgery

Laser Varicose Veins Surgery | Breast and Thyroid Cancer Surgery | Laparoscopic Colorectal Surgery | Scarless Gynecomastia Surgery



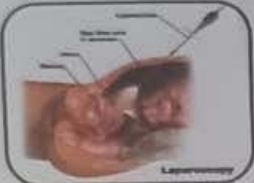

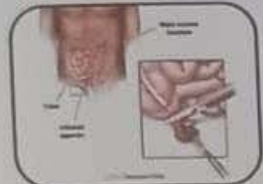

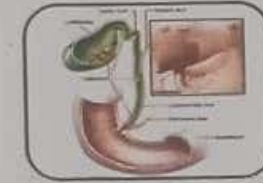

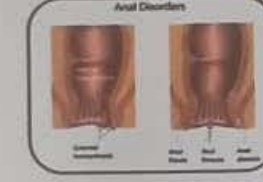

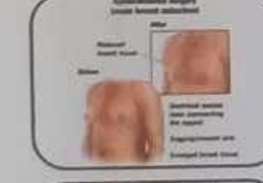

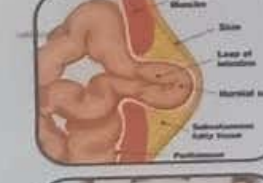

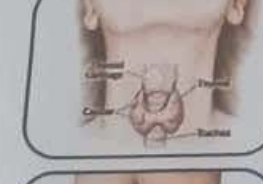

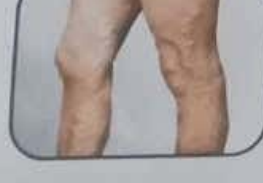

Patient name	Mrs. SARASWATHI	Age/Sex	37 Years / Female
Patient ID	20250923-135659-1DEC	Visit no	1
Referred by	Dr. A.MOHANRAO MS , GENEREL SURGEON	Visit date	23/09/2025

Whole Abdomen Scan Report

Real time B-mode Ultrasonography of Abdomen, KUB and Pelvis done

Abdomen

- Liver** : Liver filled with homogeneous parenchymal echoes. No abscess or mass lesion in the liver
- Gall Bladder** : Gall bladder appeared normal. **No calculi seen in the gall bladder.**
- Common Duct** : Commonduct appeared normal. No calculi seen in the commonduct.
- Pancreas** : Pancreas appeared normal
- Spleen** : Spleen appeared normal
- Peritoneal Cavity** : Peritoneal cavity appeared normal

KUB

- Right Kidney** : Cortex and collecting system of right kidney appeared normal. **No calculi seen.**
- Left Kidney** : Cortex and collecting system of left kidney appeared normal. **No calculi seen.**
- Bladder** : Bladder appeared normal
- Pelvis**
- Uterus** : **Not visualized h/o post hysterectomy.**
No adenexal pathology.

Mid line anterior abdominal wall defect of size 18 mm noted in umbilical region with herniation of omental fat as content.

Impression

Umbilical hernia with herniation of omental fat as content.

[Signature]
DR.K. ROSAIAH DMRD,DNB
CONSULTANT RADIOLOGIST





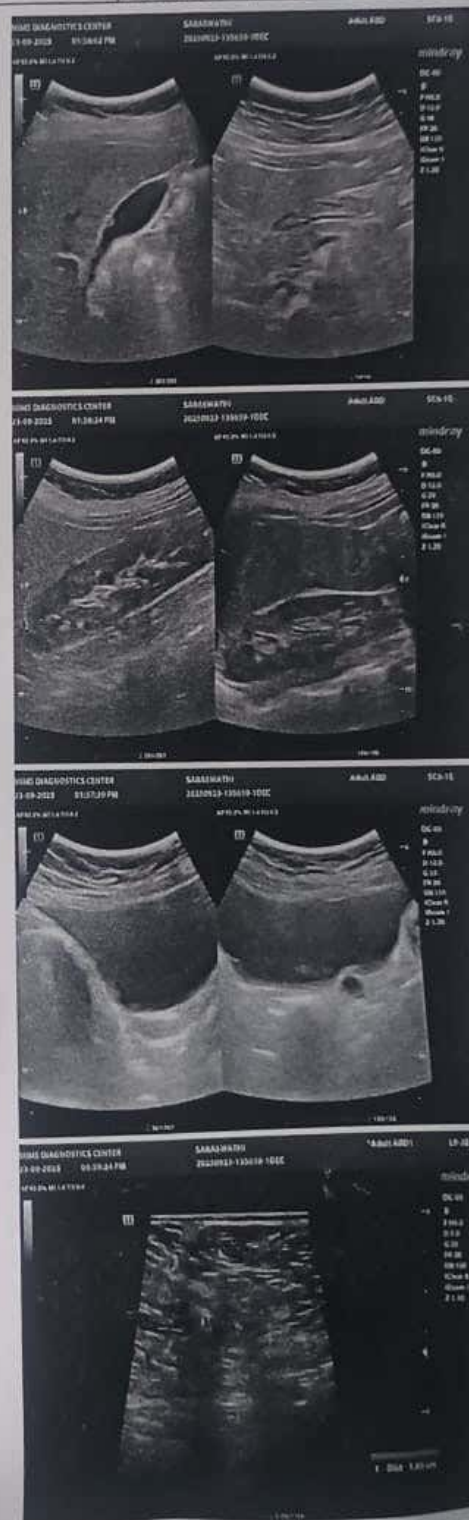

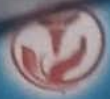

SRI SRINIVASA DIAGNOSTIC CENTRE

• PRECISE • PROMT • PROFESSIONAL

Ph : 96660 22296

12-2-17/A, Behind RTC Busstand, Main Road,
BHADRACHALAM, Bhadradri Kothagudem Dist., T.S

Patient Name: SARASWATHI

Req. No. 22,202

Ref. by Dr. A.MOHAN R/O.MS(GEN)

Date of Test: 23/Sep/2025

Age/Sex: 00 / Female

Date of Reporting: 23/Sep/2025

Test	Findings	Normal Value
------	----------	--------------

SEROLOGY/IMMUNOLOGY

Blood Group

GROUP

" O "

Rh Type

POSITIVE

Bleeding Time (BT)

2.15 Minutes

1-6 Minutes

Clotting Time (CT)

3.50 Minutes

1-6 Minutes

VDRL

Negative

Hbs Ag

Negative

H. C. V.

Negative

HIV (Tri-dot Method)

HIV-I

Negative

HIV-II

Negative

URINE ANALYSIS

Albumin

Trace

Sugar

NIL

Bile Salts

Negative

Bile Pigments

Negative

Microscopic Examination

Pus Cells

2 - 3 /HPF

R B C

NIL

Epithelial Cells

3 - 5 /HPF

Casts

NIL

Crystals

NIL

Lab Incharge

Please Correlate Clinical y or ask for review

For Sri Srinivasa Nursing Home, BCM



SRI SRINIVASA DIAGNOSTIC CENTRE

• PRECISE • PROMT • PROFESSIONAL

Ph : 96660 22296

12-2-17/A, Behind RTC Busstand, Main Road,
BHADRACHALAM, Bhadradri Kothagudem Dist., T.S

Patient Name: SARASWATHI

Req. No. 22,202

Ref. by Dr. A.MOHAN R/ O,MS(GEN)

Date of Test: 23/Sep/2025

Age/Sex: 00 Female

Date of Reporting: 23/Sep/2025

Test	Findings	Normal Value
------	----------	--------------

HAEMATOLOGY

Hemogram

Hemoglobin	89% (12.9 gms)	M:13.0 - 16.0, F:11.0-14.0
Total White Cell Count	6,500 Cells/cmm	4000 - 12000 Cells/cmm
Platelet Count	2,59,000 /cmm	1,50,000 - 3,50,000 /cmm
RBC	5.0 million/cmm	M:4.2-6.5, F:3.7-5.6 million/cmm
Hematocrit (PCV)	40.8 %	M:39-54, F:34-48 %
M.C.V	80.6 cu	75-95 cu
M.C.H	25.7 uug	26-32 uug
M.C.H.C	32.0 %	31-36 %
Differential Count		
Neutrophils	65 %	40-75 %
Lymphocytes	30 %	20-45 %
Eosinophils	05 %	1-6 %

BIO-CHEMISTRY

Blood Sugar

Random	128 mg/dl	70-160 mg/dl
--------	-----------	--------------

Blood Urea

21 mg/dl

15-40 mg/dl

Serum Creatinine

0.76 mg/dl

M:0.6-1.5, F:0.8-1.2 mg/dl

Electrolytes

Sodium	137 meq/L	135-145 meq/L
Potassium	3.74 meq/L	3.5-5.5 meq/L

Lab Incharge

For Sri Srinivasa Nursing Home, BCM

Please Correlate Clinical y or ask for review (Free) of kindly discuss.

Please Turn Over

Male
Req. No. :
Years

Sarabwan

HR : 83 bpm
P : 106 ms
PR : 134 ms
QRS : 80 ms
QT/QTcBz : 376/442 ms
PQRS/T : 64/37/26 °
RV5/SV1 : 1.095/0.649 mV

Diagnosis Information:
Sinus rhythm
Ant/septal and lateral ST-T abnormality may be due to myocardial ischemia
Abnormal ECG

Report Confirmed by:

37ffinal

